SmithNephew

A route to more effective infection management

Improve patient outcomes¹ with accurate decision making, a fast response and effective treatment choices



Start with following steps to undertake a comprehensive assessment²

- Assess patient, wellbeing and wound
- Bring in a multi-disciplinary team and informal carers to promote holistic patient assessment
- Control and treat the underlying causes and barriers to wound healing
- **Decide** appropriate treatment
- **Evaluate** and reassess the treatment and wound management outcomes

What clinical signs and symptoms of infection are present?



- · Antibiotic/antimicrobial treatment failure
- Recurrence of delayed healing on cessation of antibiotic treatment
- Delayed healing despite optimal wound/patient management
- · Low level chronic inflammation
- Low level erythema
- Friable granulation
- Covert (subtle) signs of infection

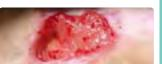

- Delayed wound healing
- Serous drainage with concurrent inflammation
- Hypergranulation
- Bleeding, friable granulation
- Epithelial bridging and pocketing in granulation tissue
- Wound breakdown & enlargement
- New or increasing pain
- · Increasing malodour

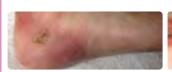

- Ervthema
- Warmth
- Oedema/swelling
- · Purulent discharge
- Increasing malodour
- Delayed wound healing

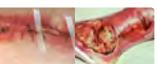

- · Spreading erythema, warmth
- May include cellulitis, crepitus
- Wound breakdown/dehiscence with or without satellite lesions
- Malaise/lethargy
- Loss of appetite
- Systemic inflammatory response
- Sepsis
- Organ dysfunction

- 1. Repeated aggressive debridement and cleanse[†] as per local protocol
- 2. Manage suspected biofilm with IODOSORB° 0.9% Cadexomer Iodine Ointment $^{7-9\Omega}$
- 3. Reassess at regular intervals as per local protocol and appropriate antimicrobials use. Two weeks' minimum treatment - may need longer than overt local infection treatment due to persistent nature of biofilms

Local wound infection management^{1,3,6}

- 1. Debride and cleanse† as per local protocol
- 2. Manage local bioburden and infection with ACTICOAT® 10‡ Antimicrobial Barrier Dressing
- 3. Reassess at regular intervals as per local protocol and following the two-week challenge principles6

Spreading or systemic infection management

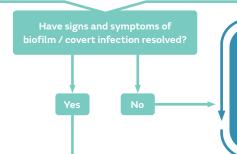

Conduct comprehensive reassessment using the

ABCDE

approach, manage host factors and refer to an appropriate specialist

Have signs and symptoms of local infection resolved?

Is the wound still stalled?

TWO-WEEK CHALLENGE

Antimicrobial dressings are recommended to be used for a minimum of two weeks' duration. After two weeks, re-evaluate and either:

- 1. discontinue if signs and symptoms of infection have resolved,
- 2. continue with antimicrobial if wound is progressing but there are still signs and symptoms, or
- 3. consider an alternative antimicrobial and refer to an appropriate specialist if no improvement.

Ω Unless iodine contraindicated.

∞For very-high risk patients and wounds (e.g. osteomyelitis), it may be appropriate to use antimicrobial treatment for longer than the two-week challenge.

For detailed product information, including indications for use, contraindications, precautions and warnings, please consult the product's Instructions for Use (IFU)

References 1. International Wound Infection Institute (IWII) Wound infection in clinical practice. Wounds International (2016). 2. Moore Z, et al. J Wound Care 28(3):154-161 (2019). 3. Weir D, Schultz G. Assessment and Management of Wound-Related Infections. In Doughty D & McNichol L (Eds.). Wound, Ostomy and Continence Nurses Society Core Curriculum: Wound Management (p. 156-180). 2016. Philadelphia: Wolters-Kluwer. 4. Wolcott RD, et al. J Wound Care 19(2): 45-53 (2010), 5. Schultz G, et al. Wound Repair Regen 25(5): 744-757 (2017). 6. Ayello EA, et al. Wounds int 1–24 (2012). 7. Roche ED, et al. Int Wound J 1–10 (2019). 8. Malone M, et al. J Antimicrob Chemother 72, 2093–2101 (2017), 9. Schwarzer S, et al. J Infect 80(3):261-270 (2020), 10. Gago M, Garcia F, Gaztelu V, Verdu J, Lopez P, Nolasco A. A comparison of three silver-containing dressings in the treatment of infected, chronic wounds. Wounds. 2008;20(10):273-278.

Photographs (from left to right) courtesy of Kerlyn Carville, Kevin Woo, and Henri Post.

◊Trademark of Smith+Nephew. All Trademarks acknowledged. ©June 2020 Smith+Nephew. 25993 | CA55374 10/20

 $^{^{\}star}$ No one sign or symptom can reliably confirm the presence of infection, and those with immunosuppression may not exhibit signs and symptoms of clinical infection.

 ^{*}Cleanse wound and periwound skin thoroughly. Should an antiseptic cleanser be selected, the product's Instructions for Use (IFU) and soak time should be followed.

 *Consider the use of DURAFIBER® Ag Silver Gelling Fibre Dressing for deep infected wounds.